

Content available at: <https://www.ipinnovative.com/open-access-journals>

International Journal of Oral Health Dentistry

Journal homepage: www.ijohd.org

Review Article

Evaluation of maxillary sinus in health and disease through CBCT imaging: A literature review

Priyanka Khanna^{1*}, Priya Singh¹, Deepak Umopathy¹, Shweta Singh¹¹Dept. of Oral Medicine and Radiology, Babu Banarsi Das College of Dental Sciences, BBD University, Lucknow, Uttar Pradesh, India

ARTICLE INFO

Article history:

Received 07-06-2024

Accepted 12-08-2024

Available online 10-10-2024

Keywords:

Maxillary sinus

Anatomical variations

Cone beam computed tomography (CBCT)

Maxillary antrum

ABSTRACT

The largest paranasal sinus in the skull is the maxillary sinus (MS) which begins on the side of the nose and extends all the way to the zygomatic process of the maxilla. The shape is pyramidal. Alveolar pneumatization, hypoplasia, antral septa, abnormal mucosal thickening, maxillary sinus hypoplasia (MSH) and exostosis are all possible anatomical variants. Any thorough mediation at the posterior region of the mouth must be performed by a specialist with extensive training in the anatomy and physiology of the maxillary sinuses. The maxillary sinuses are essential anatomical structures in dentistry, thus it's crucial to have a precise radiological evaluation of them. Cone beam computed tomography (CBCT) is considered as the standard imaging methods used in the evaluation of facial sinuses because they allow the visualization of three-dimensional (3D) images without distortions and superimpositions. We present a literature review to determine the anatomical and morphological variations which are important to know to adjust the treatment plan to yield more successful treatment using CBCT.

This is an Open Access (OA) journal, and articles are distributed under the terms of the [Creative Commons Attribution-NonCommercial-ShareAlike 4.0 License](https://creativecommons.org/licenses/by-nc-sa/4.0/), which allows others to remix, tweak, and build upon the work non-commercially, as long as appropriate credit is given and the new creations are licensed under the identical terms.

For reprints contact: reprint@ipinnovative.com

1. Introduction

The biggest paranasal sinus in the cranium is the maxillary sinus (MS), which begins on the side of the nose and extends all the way to the zygomatic process of the maxillary bone. The shape is pyramidal. The canalis sinuosus, which also contains the anterior superior alveolar nerve and blood vessels and the maxillary facial bone form and groove the interior of the MS's anterior wall. The slender canine fossa, the infraorbital foramen in the mid superior area and the infraorbital groove are three prominent markers on the anterior wall.¹⁻⁵

A person's maxilla's infratemporal surface forms the posterior wall. Along its front edge, it creates the pterygopalatine fossa. The infraorbital groove cuts through the delicate triangular orbit floor, which forms the superior

wall. On average, the sinus roof is 0.4mm thick medial to the infraorbital canal and 0.5 mm thick laterally to it and it becomes thicker as it approaches the orbital edge.⁶⁻⁹

The MS's medial wall divides the nasal cavity and sinus. It supports the inferior nasal conchae on the nasal side and is smooth on the sinus side. At the maxillary hiatus, there is a little deficiency in the medial wall, which is rectangular in form.^{10,11} In an enunciated skull, the ostium and front and rear fontanelles are formed by the sub-par turbinate, the uncinate cycle of the ethmoid bone, the lacrimal bone, the opposite plate of the palatine bone and the covering mucosa, which partially close this aperture. After passing through the semilunar fissure and into the central nasal meatus, the ostium opens onto the inferior portion of the ethmoidal infundibulum.

Possible anatomic variations include, alveolar pneumatization antral septa, aberrant mucosal thickness, hypoplasia and exostosis, maxillary sinus hypoplasia

* Corresponding author.

E-mail address: pkhanna222@gmail.com (P. Khanna).

(MSH). The maxillary sinus hypoplasia (MSH) may occur either during embryological development or as a result of injury, iatrogenic factors, or other underlying conditions. Because the hypoplastic sinus lacks a distinctive ostium, it experiences mucosal thickening due to restricted infundibular entrance. On top of that, MSH makes procedures more difficult by causing the horizontal nasal wall to enlarge at its proximal end. The septa of the maxillary sinus act as barriers to the cortical bone. The maxillary sinus floor is divided into many compartments, called breaks, by the second rate or parallel sinus walls, from which the shape emerges as a converted gothic curve. Anatomist Arthur S. Underwood was the first to study these septa and describe their characteristics; as a result, they are often referred to as Underwood's septa.^{7–18}

Among the imaging modalities that may be utilized to examine the area surrounding the maxillary sinuses are Panorama, Waters, Caldwell, Computed Tomography (CT), Magnetic Resonance Imaging (MRI) and Cone Beam Computed Tomography (CBCT). For a long time, cranial projections such as Waters, Caldwell and lateral sinus were used for paranasal sinus examinations. In order to get a good look at the maxillary sinus, it's useful to use the water's view.^{18–20} This is particularly true if you are looking for evidence of radiopacification, locally distributed mucosal lining thickening along the sinus floor, or mucosal lining thickening across the sinus wall.^{21–27}

Nowadays, plain films are seen as supplementary to more advanced imaging techniques. Because they can only show structures in two dimensions they can only provide a high-level picture of the anatomy and underlying pathoses. One benefit of CT and MRI over plain films is that it may display precise anatomic features in serial topographic slices, without the bulk volume averaging that is present in plain films. CT or MRI is the next step after a plain-film investigation confirms the disease's appearance. With CBCT a single rotation may collect several projections using a cone or pyramidal-shaped beam.^{28–41}

Potential problems that may arise after sinus floor elevation surgery are strongly influenced by the unique anatomy of the maxillary sinus. Prior research has shown a wide range of anatomical trait prevalence. In addition, other studies found different correlations between different anatomical features and age, oral health and sex. CBCT has a little higher radiation exposure than regular panoramic radiography for dento-maxillofacial imaging, although it may be suggested as a cost-effective method of dose reduction when compared to conventional medical Multi-detector computed tomography scans (MDCT).^{41–46} "The international commission on radiological protection found that compared to similar medium-field of view dental CBCT scans, the effective dosage from a conventional dental protocol scan using multidetector computed tomography (MDCT) is 1.5 to 12.3 times higher (ICRP 2007)." Dental

materials (such as amalgam, crowns and implants) and beam hardening artifacts are less pronounced during CBCT compared to Multi-slice spiral computed tomography (MSCT). Being well-versed on the various anatomic and pathologic findings in the sinuses is essential for minimizing the risk of postoperative problems after maxillary sinus floor lifts and other procedures in this area.^{47–62} The maxillary sinuses are essential anatomical structures in dentistry, thus it's crucial to have a precise radiological evaluation of them. CBCT is a valuable diagnostic imaging modality for this purpose.

Lana JP et al.³⁵ performed research to assess the accuracy of cone beam computed tomography (CBCT) scans of the maxilla, which are necessary for dental implant design, in identifying anatomical variables and pathologies of the maxillary sinus. It was found that CBCT scans of the maxilla, which are necessary for dental implant design, often revealed anatomical abnormalities and maxillary sinus infections. Particularly in the field of implantology, the identification of these diseases is significant since they might alter dental implant planning and need specialist treatment. This study's findings on anatomical differences and lesions, both in number and significance, highlight the use of computed tomography for dental implant preoperative planning.

"Hence, the purpose of the current article was to determine the anatomical and morphological variations which are important to know to adjust the treatment plan to yield more successful results using CBCT.

2. Methodology

A literature review was performed using the PubMed, MEDLINE and Scopus databases, Google scholar from year 1986 to 2024 for the normal anatomy and development of maxillary sinus and their pathologies. A review of pertinent literature on the anatomy and diseases of the maxillary sinus on CBCT imaging was conducted, with a focus on its morphology.

3. Discussion

3.1. Anatomy

3.1.1. Posterior superior alveolar artery (PSAA) and lateral wall thickness

The lateral part of the maxillary antrum and the Schneiderian layer overlying the lateral portion of maxillary antrum are supplied by the PSAA, an extension of the maxillary artery. Deep bleeding is a possibility that should be thoroughly assessed during sinus grafting surgeries. There have been reports of excessive bleeding following PSAA damage during augmentation of base of maxillary antrum using the transcresal approach. On CBCT scans, probability of visualization and detection of PSAA varied from approximately 49% to 92%. PSAA was less common

at the outermost region of the antrum lateral wall (5 to 10%), while it was more common beneath the membrane that covers the sinus (13 to 16%) or found intraosseously (29% to 72%).^{12–18} Because PSAA is minuscule and lies closely on both ends of the maxillary antrum lateral wall without creating a bone depression, it may appear to be absent in CBCT images.^{63–74}

In the meantime, CBCT imaging may be used during interventions for augmentation of floor of maxillary sinus to assess the maxillary sinus's lateral wall thickness. The overall average thickness of lateral wall of maxillary antrum was determined to be 1.6 ± 0.8 mm measured at both four millimeters apically and six millimeters apically or superiorly to floor of maxillary antrum in a retrospective examination of 209 individuals presenting with CBCT images.^{19–27}

On the other hand, the average lateral wall thickening of the instances with perforation of antrum membrane during the surgery was 2.4 ± 0.6 millimeters at both four millimeters and six millimeters apically to the floor of maxillary antrum, while the non-perforation patients had an average thickness of 1.2 ± 0.4 millimeters. Additionally, it was discovered that the thickness of maxillary antrum lateral wall is significantly linked with leftover ridge height and significantly thicker in individuals with partial edentulism than in circumstances of full edentulism. The thickness of the maxillary antrum lateral wall and the measurement of the diameter of PSAA exhibited a favorable connection.^{28–32}

The frequency of inadvertent maxillary sinus discoveries in orthodontic cone-beam computed tomography (CBCT) pictures was examined by Pazera P et al. in their 33- study. Of all CBCTs, 65 had incidental abnormalities in the maxillary sinus, accounting for 46.8% of the total. Three types of accidental observations were found: flat mucosal thickening (23.7%), polypoid mucosal thickening (19.4%) and acute sinusitis symptoms (3.6%). Incidental maxillary sinus abnormalities unrelated to the main reason are seen in a significant number of CBCTs performed for orthodontic diagnostic purposes.

3.1.2. Pneumatization

The constant expansion of the paranasal sinuses, a condition known as sinus pneumatization, is a normal physiological function. A person's sinuses make their voice more resonant, help shape their face and even warm and humidify the air that is inspired to a certain extent. Localized alterations in the dimensions of both hard and soft tissues are facilitated by tooth loss. Implant placement at the back of the upper jaw might be challenging due to the presence of maxillary sinus approximation and bone loss. The maxillary sinuses, out of the four paranasal sinuses, are the most relevant to dental care because of their close proximity to teeth. The process of pneumatization occurs

when the sinuses cavities are created and filled with air during the development of the maxillary bone.^{34–42,75} The most common anatomical area is the alveolar process, however pneumatization also causes the maxillary sinuses to enlarge into neighboring tissues. A lot of people still don't understand the procedure. Genetics, craniofacial traits, bone density, sinus operations, growth hormones, air pressure inside the sinus cavity, natural aging and nasal mucous membrane pneumatization are some of the factors that have been shown to influence maxillary sinus pneumatization in clinical studies.^{43–48}

In a population from southern Iran, Shahidi S et al.,(2016)⁴⁹ employed CBCT to determine normal variations of the maxillary sinus. Axillary images were employed to evaluate a range of anatomic anomalies, including anterior pneumatization, exostosis and hypoplasia. The precise positioning of the PSAA and the height and location of the sinus septa were also assessed. The study discovered that there were frequent anatomical variations in the maxillary sinuses in maxilla CBCT. Preoperative CBCT imaging appears to be quite helpful in better analysing the maxillary sinus architecture and PSAA placement prior to surgery. The surgical treatment plan may then be adjusted using this information to get improved results.

A narrative review of the application of cone beam computed tomography (CBCT) in evaluating the architecture and common disorders of the maxillary sinuses was presented by Yeung AWK et al.,(2022).⁶⁸ Information was given on the location, morphometric properties and rate of detection and visualization. Anatomical features of the sinuses that were investigated included pneumatization of the sinuses, hypoplasia, septa, main and auxiliary sinus ostia and the posterior superior alveolar artery. The pathology assessment included antrolith, mucous retention cysts and membrane thickening in periapical/ periodontal lesions. Procedures that include the extraction of teeth, the insertion of implants or the elevation of the sinus floor are all performed in close proximity to the sinus floor, thus it is crucial to observe and evaluate the maxillary sinus before these operations. Periodontal bone loss and other sinus pathologies might be accompanied with odontogenic lesions.

Table 1: Important features of some recent studies conducted on CBCT use in evaluation of maxillary sinus

Authors	Origin	Objective	Age group / status	Findings	Conclusion
Al-Zahrani MS et al (2020) ⁶³	Saudi population	Using cone beam computed tomography (CBCT) to find out how often septa are seen, how they look like and how they relate to age and gender	Adult /Healthy	There were 370 sinuses (or 37% of the total) with maxillary septa, affecting around 46% of the participants in the study. Approximately 64% of the septa were located on the right side and 85% of the septa were orientated medially. For the right sinuses, the average septal height was 6.06mm (0.84), whereas for the left sinuses, it was 5.70mm (0.93). One hundred ten individuals, or 20% of the total, had multiple septa. In contrast to 34% of females, 58.5% of men exhibited septa	The presence and quantity of septa were positively correlated with age. The majority of the subjects in the study had maxillary sinus septa, which might be any height or orientation. Prior to maxillary sinus augmentation, it is crucial to thoroughly evaluate various anatomic variations, especially in elderly individuals.
Pei J et al (2020) ⁶⁴	Western Chinese population	Exploring the connection between the maxillary sinus and the first and second molars using cone-beam computed tomography in a sample of western Chinese people	Adult/ Healthy	In terms of the space between the maxillary sinus and the roots of the upper teeth, neither sex nor side had any bearing. The maxillary sinus, which is located between the roots of the upper teeth, becomes broader as individuals age. The second tooth's mesiobuccal root was closest to the maxillary sinus.	When there was a cross-section of the maxillary sinus above the root apex and the root was not contacting the sinus border, the majority of associations occurred. The back teeth of the upper jaw are unlike any other teeth because of their intricate architecture and their close relationship to the sinus. For patients in western China undergoing dental clinical treatments such as root canal therapy, tooth extraction, dental implant, etc., these results may provide useful reference information.

Continued on next page

Table 1 continued

Toprak ME et al (2021) ⁶⁵	Turkish population	Using cone beam computed tomography (CBCT) to examine the frequency, shape, location, origin, orientation of maxillary sinus septa in dentate, fully edentulous and partly edentulous sinus areas and potential patient-related variables were also considered.	Adult/Healthy	Results showed that middle third area of totally edentulous sinus areas had a much greater incidence of septa. In 204 patients (98.08%), the average septal height was 6.34 (3.05)mm and the average orientation was bucco palatal.	Anatomical structures that are often seen include maxillary sinus septa. An accurate radiographic characterization of the anatomical components in the maxillary sinuses is necessary to prevent any difficulties during sinus augmentation.
Shaul Hameed K et al (2021) ⁶⁶	Saudi population	Using Cone beam computed tomography (CBCT) was used to assess the horizontal and vertical connection types of posterior root apices to the maxillary sinus floor (MSF) in the Al-Qassim (Saudi) population	Adult/Healthy	The average distance between the apices of the second premolars in the upper jaw was between 4.63 and 6.49mm. On the right second molar of the maxilla, the average distance between the apices of the posterior teeth and the metatarsal shaft varied from 0.68 ± 0.39mm on the distobuccal root (DBR) to 3.93 ± 1.26mm on the palatal root (PR) of the left first molar. In both the male and female groups, a comparable outcome was seen in the maxillary second molar DBR (0.69 ± 1.17mm) from the study. Vertical relations of type 2 and type 2H were the most common types of horizontal relations	The results of this study indicate that the roots of maxillary molars are closer to the maxillary sinus foundation (MSF) than those of premolars. Additionally, the type 2 vertical and type 2H horizontal distributions of these teeth indicate that CBCT evaluation of the maxillary sinus floor and tooth anatomy should precede treatment planning.”
Chaves LLV et al (2022) ⁶⁷	Brazilian population	Evaluation of the possibility of maxillary sinus abnormalities using cone-beam computed tomography (CBCT) images in patients who underwent upper jaw dental implants.	Adult/Diseased	A higher risk of mucosal thickening and non-specific opacification was associated with implants placed within 2mm of the cortex of the sinus floor. 13 implants (46.7% of the total) had at least one abnormality related to the sinuses and of the 5 implants (n = 5) that had two-thirds or more of their total length within the maxillary sinus, all of them had at least one abnormality related to the sinuses	Dental implants placed close to or within the sinus were significantly associated with sinus abnormalities, including non-specific opacification and mucosal thickening, according to this research.

Continued on next page

Table 1 continued

Yeung AWK et al.(2022) ⁶⁸	Chinese population	Providing a narrative overview of the use of cone beam computed tomography (CBCT) in assessing maxillary sinus anatomy and prevalent diseases	Adult / Diseased	Details on the location, morphometric features and detection/visualization rate were provided. Sinus pneumatization, hypoplasia, septa, main and auxiliary sinus ostia and the posterior superior alveolar artery were among the sinus anatomical characteristics that were examined. Membrane thickening in periapical/periodontal lesions, mucous retention cyst and antrolith were all part of the pathology evaluation.	Procedures that include the extraction of teeth, the insertion of implants, or the elevation of the sinus floor are all performed in close proximity to the sinus floor, thus it is crucial to observe and evaluate the maxillary sinus before these operations
Eid EA et al.(2022) ⁶⁹	Egyptian population	To accomplish two things: (1) find out whether cone-beam computed tomography images are more accurate than digital periapical radiographs when it comes to evaluating the relationship between the maxillary molar roots and the maxillary sinus floor and (2) identify any periapical radiographic features that might show that the roots are actually sticking out of the sinus cavity.	Adult/ Diseased	Periapical radiography showed a 73% accuracy rate in showing the sinus-root link, even if the findings of the two methods were significantly different. In addition, the fact that the dura mater remains intact provides strong evidence (with a reliability of over 70%) that the root is situated outside the sinus and the converse is also true	In cases when the root is situated outside of the sinus, the digital periapical approach proved to be an appropriate means of evaluating the sinus-root connection. The disruption of the dura mater is a very suggestive periapical sign of root penetration into the maxillary sinus.”
Talwade P et al.(2023) ⁷⁰	Indian population	They performed research to determine the frequency of accidental paranasal sinus diseases seen on CT scans taken by youngsters	Pediatric/ Diseased	The number of participants with incidental sinus diseases was 72 (31.03%) out of a total of 232. Of the patients examined, 36 had several sinus diseases, 28 had involvement of a single sinus and four did not exhibit any growth of the frontal sinus by the age of eleven. At the age range of 6-7 years, four of the participants had disease in numerous sinuses and none of them had developed a frontal sinus	Almost the same frequency as in adults occurs in the asymptomatic pediatric population when it comes to sinus diseases. Supposedly the children are at risk for upper respiratory tract infections and related complications. In that case, it is important to diagnose them early on to help with orofacial discomfort that has no clear cause.

Continued on next page

Table 1 continued

Kim JH et al.(2023) ⁷¹	Korean population	To see if there were any changes in patients who had thickened mucosal tissue in their maxillary sinuses before surgery and whether this was a risk factor for sinusitis after maxillary dental implant	Adult/ Diseased	At the post-treatment assessment, the research did not find a significant improvement in maxillary sinus mucosal thickness (MSMT), even when several subgroups were included.	Better results for patients with preoperative maxillary sinus mucosal thickness may be achieved by cooperation between otolaryngologists and dentists, as well as through radiographic evaluations of the sinuses before surgery.
Fischborn AR et al.(2023) ⁷²	Brazilian population	To evaluate the effectiveness of panoramic radiography (PR) and cone beam computed tomography (CBCT) in identifying infected maxillary sinuses.”	Adult/ Diseased	While Panoramic Radiography is currently confined to initial diagnosis, it was determined that CT/CBCT are the most suitable imaging techniques for evaluating pathological alterations in the maxillary sinuses.	CBCT are the most suitable imaging techniques for evaluating pathological alterations in the maxillary sinuses
Altayar BA et al (2023) ⁷³	Chinese population	To examine CBCT scans to learn more about the maxillary sinus septa’s three-dimensional anatomy.	Adult/ Healthy	About 47% of sinuses and 63.9% of patients had maxillary sinus septa. Septa were 5.2 mm tall on average. “A total of 30.2% of patients had septa in both maxillae, whereas 15.7% had septa in the right and 18% in the left. There are a lot of septa that started on the floor (54.5%), some in the center (43%), some oriented coronally (66%) and others with a whole arrangement (58.2%).	Results indicate that the septa prevalence, locations, orientations and morphology are comparable to the greatest levels reported in the literature thus far. Consequently, CBCT imaging of the maxillary sinus is advised for safe dental implantation when sinus floor elevation is being considered.”

3.1.3. Hypoplasia

Maxillary sinus hypoplasia (MSH) results in a smaller antrum cavity space than sinus pneumatization. This appears to be a favorable situation at first since there is enough space between the sinus floor and the dentoalveolar area. On the other hand, the frequency of sinus mucosal thickness and obstructed ostium was observed to be significantly higher when there is evidence of MSH in CBCT pictures. According to reports, the frequency of MSH ranges from 0.2% to 50%.^{32–42,75} The majority of patients fell into either type II (26%) having features like poorly defined or missing infundibular tract, hypoplastic uncinete process and moderate MSH or type I (69% having features of patent infundibular tract, normal uncinete process and mild hypoplasia). A minority (5%) with significant sinus hypoplasia and no uncinete process, was explained by type III. In rare cases, aplasia may be discovered accidentally during CBCT imaging. (Figure 1) Sinus hypoplasia did not appear to have an impact on the health or functionality of dentoalveolar frameworks, including open bite, facial asymmetry, or swaying of occlusal plane, aside from sinus healthiness. Any substantial mediation at the back of the mouth needs to be done by a professional who has studied the anatomy and physiology of the maxillary sinuses extensively.^{43–47,76} There are two possible times when maxillary sinus hypoplasia (MSH) occurs: during embryological development or as a result of injury, iatrogenic factors, or other underlying conditions. Because the hypoplastic sinus lacks a distinctive ostium, it experiences mucosal thickening due to restricted infundibular entrance. On top of that, MSH makes procedures more difficult by causing the horizontal nasal wall to enlarge at its proximal end.^{48–60}

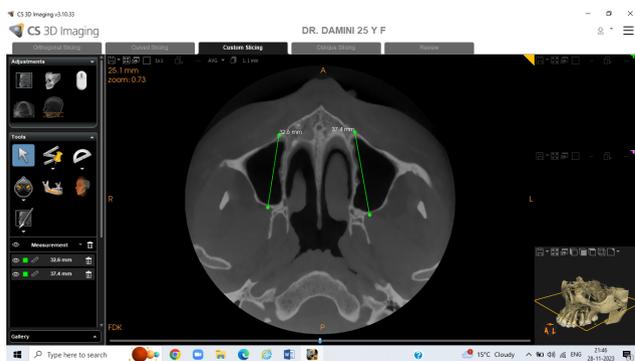

Figure 1: Tracing by using cs3d 3.10 software showing maxillary sinus hypoplasia in CBCT

3.1.4. Sinus augmentation

A maxillary sinus elevation treatment should be used to enhance the quantity of bone below floor of maxillary antrum in implant situations when the extensively resorbed



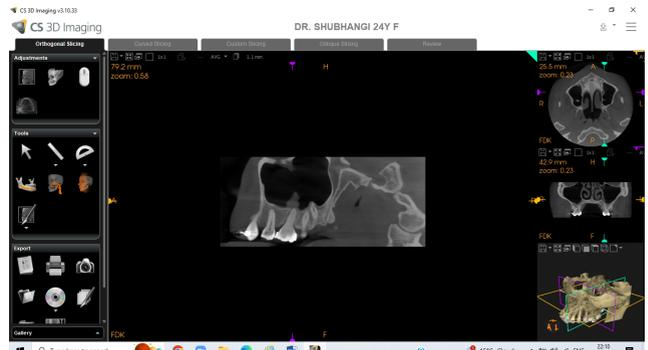

Figure 2: Tracing by using cs3d 3.10 software showing enostosis in maxillary sinus in CBCT

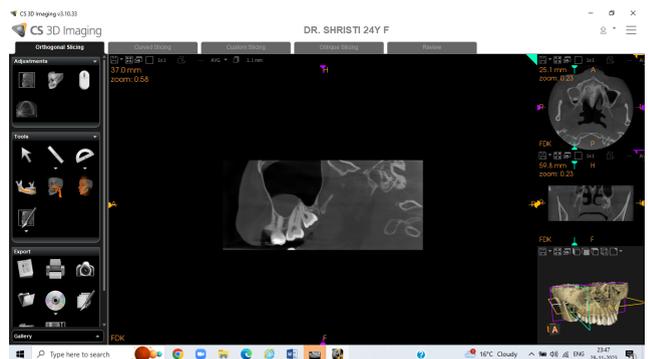

Figure 3: Tracing by using cs3d 3.10 software showing maxillary sinus polyp in CBCT

alveolar bone crest was inadequate to support an implant. Following five to six months of recovery, the volume of the bone graft dropped by 25% on an average, according to recent CBCT studies. There was a mean reduction in graft volume of twenty-eight to forty percent from six months to three years following grafting.^{40–63,76} But four to seven months following surgery, no such appreciable decrease in the volume of graft was discovered in one CBCT investigation. For an implantation to be effective, the density of bone minerals is just as crucial as volume of bone. It was discovered that there was a strong association between the gray level evaluated at the insertion sites of dental implants in CBCT images and the actual calcified material content calculated at the implant locations. Furthermore, during four to seven months of subsequent follow-up, the gray level of the regions grafted by bovine bone fragments stayed steady.^{52–63}

3.1.5. Septa

The maxillary sinus floor is divided into many compartments, called breaks, by the second rate or parallel sinus walls, from which the shape emerges as a converted gothic curve. (Figure 4) Anatomist Arthur S. Underwood was the first to study these septa and describe

their characteristics; as a result, they are often referred to as Underwood's septa.^{7,8}

Neugebauer J et al.,³¹ performed research to evaluate the need for suitable imaging before sinus floor elevation by retrospectively determining the prevalence of septa in the maxillary sinus using computed tomography (CBCT). With respect to the sinuses, 47% of patients and 33.2% of septa were detected. Regarding age, sex and side, there was no statistically significant variation in prevalence. Although 13.7% of individuals with septa had one in each sinus, 24.6% had one in only one sinus. A small percentage of individuals (8.7%) had additional combinations, with up to three septa per sinus. With 256 septa, the first molar area was the most prevalent location for septa.

Li J et al.,⁷⁶ “analyzed the maxillary sinus septum of Han nationality in the Jiangsu region using cone-beam computed tomography (CBCT) in conjunction with Simplant software to determine the anatomical basis for oral implant surgery following maxillary sinus lifting and to provide surgical instructions for the procedure. The proportion of the occurrence of maxillary sinus septa in 424 subjects was 44.81% and 21.23% of the subjects (n=90) had multiple sinus septa, while 20.52% had bilateral sinus septa (n=87) in total, 848 maxillary sinuses were included for this analysis and 32.67 percent, or 277 sinuses, had septa. Gender, age and tooth presence/absence had no statistically significant correlation with septa prevalence. The median position of septa in the maxillary sinus was the most common, at 59.94%. In the right maxillary sinus, the average height of the sinus septa was 5.90 ± 3.65 mm, whereas in the left sinus, it was 5.54 ± 2.87 mm. Sinus septa in the right maxillary sinus averaged 8.15 ± 2.40 mm in length, whereas those in the left maxillary sinus averaged 7.88 ± 2.73 mm.

Orhan K et al.,⁴³ used cone beam computed tomography (CBCT) for maxillary sinus surgical procedures to assess the frequency, height, placement and shape of maxillary sinus septa in children with mixed dentition, adults with partial or full dentition and edentulous individuals. Septa involving the maxillary sinus segments were seen in 58% of cases. Septa ranging from totally edentulous (CE) in 13 cases (3.2% of the total), edentate in 198 cases (53.9%) and mixed dentition in 14 cases (3.8%) were seen in the maxillary segments. In terms of septum height, there were no discernible changes according to age or gender. Having said that, compared to edentate and CE individuals, partly edentulous patients had greater maxillary sinus septa. Extensive examination using a suitable radiographic approach was important to minimize any difficulties during sinus surgery, since septa of varying heights and courses occurred in all areas of the maxillary sinus.

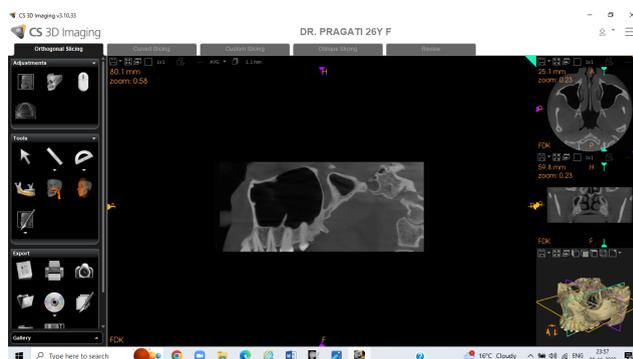

Figure 4: Tracing in CBCT by using cs3d 3.10 software for septa in maxillary sinus

3.2. Pathology

3.2.1. Membrane thickening associated with periapical lesions

Thickening of the sinus membrane was frequently observed in teeth with endodontic involvement. Numerous studies have reported on it. In a single research study, the membrane of the sinuses was shown to be much thicker in individuals with concomitant teeth exhibiting apical disease than normal controls.^{22–32} According to an additional research study, the average incidence of membrane thickening was found to be 41.5% in patients with apical periodontitis who had no associated teeth. However, this number rose to approximately 70% in patients who had visible minor modifications in the structure of the bone to an established radiolucent periapical region and it reached 100% in individuals with severe cases of the disease.^{33–36,75}

A more contemporary study's outcomes supported earlier findings, showing that teeth having periapical lesions were more probable to be related to sinuses with greater than two mm membrane thickening. When periapical lesions are present, the likelihood of membrane thickening might increase up to three times higher than in the absence of periapical lesions. For sinus membrane thickening to occur, the periapical lesion did not always need to come into contact with or penetrate the sinus floor. The degree of thickening was likewise unaffected by the quantity of related root canal treatments.^{37–43,76}

3.2.2. Membrane thickening associated with periodontal lesions

Membrane thickening appeared to be more common in teeth with more extensive periodontal degeneration, which is similar to periapical lesions. Those with extensive periodontal bone loss had a 4.6-fold higher likelihood of membrane thickening compared to those with minor bone loss. (Figure 5) Membrane thickening was 1.6 and 3.5 times greater more common in individuals experiencing class II and class III furcation

lesions, respectively, compared to those lacking furcation involvement. Additionally, thickening of maxillary sinus membrane was found to be 2.4–5.6 fold more common when there were any transverse intra-bony pockets than in the absence of such pockets. At four months, the thickening of sinus membrane would completely resolve with the removal of the periodontally affected tooth.^{40–55,76}

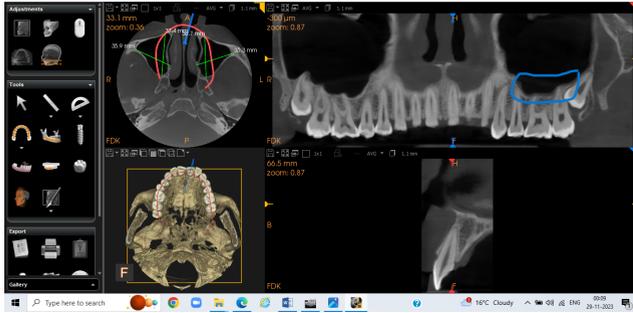

Figure 5: Tracing in CBCT by using cs3d 3.10 software for mucosal thickening of maxillary sinusitis

3.2.3. Mucous retention cyst (MRC)

A common location for MRCs is the maxillary sinus; ten percent to thirty percent of the maxillary sinus had MRCs. Within a single sinus, up to four MRCs have been recorded. Rather than on the roof, MRCs were more frequently found at the walls of maxillary antrum and floor. If a tooth had endodontic therapy, periapical lesions, or had significant bone loss, the likelihood of MRCs on the floor of maxillary antrum was increased.^{34–54,75,76}

3.2.4. Antrolith

A calcified lump in the maxillary antrum is called an antrolith. Between 0.6% and 8.4% of maxillary antrum had antroliths. They could be amorphous, linear, or punctate. Instead of being in the premolar area, the majority of them were situated on the floor of sinus in the molar area. The highest cross-sectional area estimated based on coronal slices revealed that the measurement of an antrolith ranged from 1 to 91mm². According to another study, the average measurements were 3.5± 2.1mm in height, 4.1± 2.9mm in breadth and 5.6± 4.4mm in length.^{31–51,75,76} Although it would seem intuitively that having antroliths would increase the likelihood of membrane perforation after implant placement when sinus floor elevation is occurring at the same time, however study findings did not support this theory.^{21–29}

3.2.5. Foreign bodies

Latrogenic entry of foreign bodies into the maxillary sinus can occasionally happen because the dentoalveolar area and the maxillary sinus floor are so close together. CBCT imaging can be used to pinpoint the foreign substances. For

instance, one study found that 27 individuals had dental implants, tooth pieces, whole teeth, dental burs, root filling material, dental impression material placed inside their maxillary sinus.^{61–65} During root canal therapy, a perforated root could allow a large amount of root filling material to be forced into the maxillary antrum cavity. In the meantime, even in cases where a substantially atrophic edentulous ridge was present, the majority of dental implant patients that were placed into the sinus did not have a preoperative CBCT exam.^{42–49,76}

4. Conclusion

A number of variables, including the maxillary sinus's complicated anatomy, increase the risk of surgical difficulties around sinus floor elevation. Prior to surgery, a CBCT three-dimensional radiographic examination might aid in diagnosis and treatment planning. Analytical features with varying frequencies have been documented in earlier research. In addition, other studies found different correlations between different bones and factors including age, gender and oral health. "While chest computed tomography (CBCT) does expose patients to slightly more radiation than regular panoramic radiography for dento maxillofacial imaging, it is still a viable option for low-cost dose-sparing scans compared to conventional medical computed tomography (MDCT).

Also, CBCT has less beam hardening artifacts from dental materials (such as amalgam, crowns and implants) compared to MSCT. Comprehending the various anatomical and pathologic features in the sinuses is essential for minimizing the risk of postoperative problems after maxillary sinus floor lifts and other procedures in this area." Recognizing anatomic variations of the maxillary sinuses in CBCT is noteworthy, considering the importance of the maxillary sinuses as clinically relevant anatomic structures and the need for precise and conclusive radiological assessment.

Anatomical differences of the maxillary sinus are often seen in maxillary CBCT, OPG and PNS. Due to the fact that these diseases might impact surgical planning and need specialist treatments, it is essential for them to be identified in dental practice. Without a doubt, CBCT preoperative imaging is useful for evaluating the normal variations and maxillary sinus morphology, which may be utilized to modify the surgical treatment plan for effective and satisfactory outcomes.

5. Source of Funding

None.

6. Conflict of Interest

None.

References

- Faramarzi M, Babaloo AR, Oskouei SG. Prevalence, height, and location of antral septa in Iranian patients undergoing maxillary sinus lift. *J Periodontol Implant Dent*. 2009;1(1):43–7.
- Stammlerberger H. Endoscopic endonasal surgery—concepts in treatment of recurring rhinosinusitis. Part I. Anatomic and pathophysiologic considerations. *Otolaryngol Head Neck Surg*. 1986;94(2):143–7.
- Weed DT, Cole RR. Maxillary sinus hypoplasia and vertical dystopia of the orbit. *Laryngoscope*. 1994;104(6):758–62.
- Kapoor PKD, Kumar BN, Watson SD. Maxillary sinus hypoplasia. *J Laryngol Otol*. 2002;116(2):135–7.
- Pommer B, Ulm C, Lorenzoni M, Palmer R, Watzek G, Zechner W. Prevalence, location and morphology of maxillary sinus septa: systematic review and meta analysis. *J Clin Periodontol*. 2012;39(8):769–73.
- Kim MJ, Jung UW, Kim CS, Kim KD, Choi SH, Kim CK, et al. Maxillary sinus septa: prevalence, height, location, and morphology. A reformatted computed tomography scan analysis. *J Periodontol*. 2006;77(5):903–8.
- Koymen R, Gocmen-Mas N, Karacayli U, Ortakoglu K, Ozen T, Yazici AC. Anatomic evaluation of maxillary sinus septa: surgery and radiology. *Clin Anat*. 2009;22(5):563–70.
- Krennmair G, Ulm C, Lugmayr H. Maxillary sinus septa: incidence, morphology and clinical implications. *J Craniomaxillofac Surg*. 1997;25(5):261–5.
- Krennmair G, Ulm CW, Lugmayr H, Solar P. The incidence, location, and height of maxillary sinus septa in the edentulous and dentate maxilla. *J Oral Maxillofac Surg*. 1999;57(6):667–71.
- Naitoh M, Suenaga Y, Kondo S, Gotoh K, Arijji E. Assessment of maxillary sinus septa using cone-beam computed tomography: etiological consideration. *Clin Implant Dent Relat Res*. 2009;11(1):e52–8.
- Mavrodi A, Paraskevas G. Evolution of the paranasal sinuses' anatomy through the ages. *Anat Cell Biol*. 2013;46(4):235–8.
- Castruita AN, Serna NL, López SG. Prenatal development of the maxillary sinus: a perspective for paranasal sinus surgery. *Otolaryngol Head Neck Surg*. 2012;146(6):997–1003.
- Standing S. Gray's anatomy: the anatomical basis of clinical practice. 41st ed. London, United states: Elsevier; 2015.
- Lang J. Clinical anatomy of the nose, nasal cavity, and paranasal sinuses. New York: Thieme Medical Publishers In.; 1989.
- Duncavage JA, Becker SS. The maxillary sinus: medical and surgical management. New York: Thieme Medical Publishers; 2011.
- Chanavaz M. Maxillary sinus: anatomy, physiology, surgery, and bone grafting related to implantology: eleven years of surgical experience (1979–1990). *J Oral Implantol*. 1990;16(3):199–209.
- Eberhardt JA, Torabinejad M, Christiansen EL. A computed tomographic study of the distances between the maxillary sinus floor and the apices of the maxillary posterior teeth. *Oral Surg Oral Med Oral Pathol*. 1992;73(3):345–6.
- Kilic C, Kamburoglu K, Yuksel SP, Ozen T. An assessment of the relationship between the maxillary sinus floor and the maxillary posterior teeth root tips using dental cone-beam computerized tomography. *Eur J Dent*. 2010;4(4):462–7.
- Roque-Torres GD, Ramirez-Sotelo LR, Vaz SL, Bóscolo SM, Bóscolo FN. Association between maxillary sinus pathologies and healthy teeth. *Braz J Otorhinolaryngol*. 2016;82(1):33–8.
- Kim MJ, Jung UW, Kim CS, Kim KD, Choi SH, Kim CK, et al. Maxillary sinus septa: prevalence, height, location, and morphology: a reformatted computed tomography scan analysis. *J Periodontol*. 2006;77(5):903–8.
- Krennmair G, Ulm CW, Lugmayr H, Solar P. The incidence, location, and height of maxillary sinus septa in the edentulous and dentate maxilla. *J Oral Maxillofac Surg*. 1999;57(6):667–71.
- Underwood AS. An inquiry into the anatomy and pathology of the maxillary sinus. *J Anat Physiol*. 1910;44(4):354–69.
- Lee WJ, Lee SJ, Kim HS. Analysis of location and prevalence of maxillary sinus septa. *J Periodontal Implant Sci*. 2010;40(2):56–60.
- Ferrín LM, García CC, Gil SG, Diago MP, Diago MP. Prevalence, location, and size of maxillary sinus septa: panoramic radiograph versus computed tomography scan. *J Oral Maxillofac Surg*. 2011;69(2):507–11.
- Plata DV, Hovey LR, Peach CC, Alder ME. Maxillary sinus septa: a 3-dimensional computerized tomographic scan analysis. *Int J Oral Maxillofac Implants*. 2002;17(6):854–60.
- Santana HG, Diago MP, Carbó JG, Bröker MS. A study of the septa in the maxillary sinuses and the subantral alveolar processes in 30 patients. *J Oral Implantol*. 2007;33(6):340–3.
- Bell GW, Joshi BB, Macleod RI. Maxillary sinus disease: diagnosis and treatment. *Br Dent J*. 2011;210(3):113–8.
- Kqiku L, Biblekaj R, Weiglein AH, Kqiku X, Städtler P. Arterial blood architecture of the maxillary sinus in dentate specimens. *Croat Med J*. 2013;54(2):180–4.
- Flanagan D. Arterial supply of maxillary sinus and potential for bleeding complication during lateral approach sinus elevation. *Implant Dent*. 2005;14(4):336–8.
- Lovaso K, Kachlik D, Rozpravkova M, Matusevska M, Ferkova J, Kluchova D. Three-dimensional CAD/CAM imaging of the maxillary sinus in ageing process. *Ann Anat*. 2018;218:69–82.
- Neugebauer J, Ritter L, Mischkowski RA, Dreiseidler T, Scherer P, Ketterle M, et al. Evaluation of maxillary sinus anatomy by cone-beam CT prior to sinus floor elevation. *Int J Oral Maxillofac Implants*. 2010;25(2):258–65.
- Hassan BA. Reliability of periapical radiographs and orthopantomograms in detection of tooth root protrusion in the maxillary sinus: correlation results with cone beam computed tomography. *J Oral Maxillofac Res*. 2010;1(1):e6.
- Pazera P, Bornstein MM, Pazera A, Sendi P, Katsaros C. Incidental maxillary sinus findings in orthodontic patients: a radiographic analysis using cone-beam computed tomography (CBCT). *Orthod Craniofac Res*. 2011;14(1):17–24.
- Ritter L, Lutz J, Neugebauer J, Scheer M, Dreiseidler T, Zinser MJ, et al. Prevalence of pathologic findings in the maxillary sinus in cone-beam computerized tomography. *Oral Surg Oral Med Oral Pathol Oral Radiol Endod*. 2011;111(5):634–40.
- Lana JP, Carneiro PM, Machado V, De Souza P, Manzi FR, Horta MCR. Anatomic variations and lesions of the maxillary sinus detected in cone beam computed tomography for dental implants. *Clin Oral Implants Res*. 2012;23(12):1398–403.
- Rege IC, Sousa TO, Leles CR, Mendonça EF. Occurrence of maxillary sinus abnormalities detected by cone beam CT in asymptomatic patients. *BMC Oral Health*. 2012;12:30.
- Gracco A, parenti SI, Ioele C, Bonetti GA, Stellini E. Prevalence of incidental maxillary sinus findings in Italian orthodontic patients: a retrospective cone-beam computed tomography study. *Korean J Orthod*. 2012;42(6):329–34.
- Brüllmann DD, Schmidtman I, Hornstein S, Schulze RK. Correlation of cone beam computed tomography (CBCT) findings in the maxillary sinus with dental diagnoses: a retrospective cross-sectional study. *Clin Oral Investig*. 2012;16(4):1023–9.
- Lu Y, Liu Z, Zhang L, Zhou X, Zheng Q, Duan X, et al. Associations between maxillary sinus mucosal thickening and apical periodontitis using cone-beam computed tomography scanning: a retrospective study. *J Endod*. 2012;38(8):1069–74.
- Tolstunov L, Thai D, Arellano L. Implant-guided volumetric analysis of edentulous maxillary bone with cone-beam computerized tomography scan. Maxillary sinus pneumatization classification. *J Oral Implantol*. 2012;38(4):377–90.
- Dobele I, Kise L, Apse P, Kragis G, Bigestans A. Radiographic assessment of findings in the maxillary sinus using cone-beam computed tomography. *Stomatologija*. 2013;15(4):119–22.
- Nazri M, Bux SI, Tengku-Kamalden TF, Ng KH, Sun Z. Incidental detection of sinus mucosal abnormalities on CT and MRI imaging of the head. *Quant Imaging Med Surg*. 2013;3(2):82–8.
- Orhan K, Seker BK, Aksoy S, Bayindir H, Berberoğlu A, Seker E. Cone beam CT evaluation of maxillary sinus septa prevalence, height, location and morphology in children and an adult population. *Med*

- Princ Pract.* 2013;22(1):47–53.
44. Shahbazian M, Vandewoude C, Wyatt J, Jacobs R. Comparative assessment of panoramic radiography and CBCT imaging for radiodiagnosics in the posterior maxilla. *Clin Oral Investig.* 2014;18(1):293–300.
 45. Shiki K, Tanaka T, Kito S, Sato NW, Takeda SM, Oda M, et al. The significance of cone beam computed tomography for the visualization of anatomical variations and lesions in the maxillary sinus for patients hoping to have dental implant-supported maxillary restorations in a private dental office in Japan. *Head Face Med.* 2014;10(20).
 46. Vogiatzi T, Kloukos D, Scarfe WC, Bornstein MM. Incidence of anatomical variations and disease of the maxillary sinuses as identified by cone beam computed tomography: a systematic review. *Int J Oral Maxillofac Implants.* 2014;29(6):1301–14.
 47. Block MS, Dastoury K. Prevalence of sinus membrane thickening and association with unhealthy teeth: a retrospective review of 831 consecutive patients with 1,662 cone-beam scans. *J Oral Maxillofac Surg.* 2014;72(12):2454–60.
 48. Raghav M, Karjodkar FR, Sontakke S, Sansare K. Prevalence of incidental maxillary sinus pathologies in dental patients on cone-beam computed tomographic images. *Contemp Clin Dent.* 2014;5(3):361–5.
 49. Shahidi S, Zamiri B, Danaei SM, Salehi S, Hamedani S. Evaluation of Anatomic Variations in Maxillary Sinus with the Aid of Cone Beam Computed Tomography (CBCT) in a Population in South of Iran. *J Dent (Shiraz).* 2016;17(1):7–15.
 50. Tian XM, Qian L, Xin XZ, Wei B, Gong Y. An Analysis of the Proximity of Maxillary Posterior Teeth to the Maxillary Sinus Using Cone-beam Computed Tomography. *J Endod.* 2016;42(3):371–7.
 51. Bornstein MM, Seiffert C, Ferrín LM, Fodich I, Jacobs R, Buser D, et al. An Analysis of Frequency, Morphology, and Locations of Maxillary Sinus Septa Using Cone Beam Computed Tomography. *Int J Oral Maxillofac Implants.* 2016;31(2):280–7.
 52. Alkurt MT, Peker I, Degerli S, Cebeci AR, Sadik E. Comparison of cone-beam computed tomography and panoramic radiographs in detecting maxillary sinus septa. *J Istanbul Univ Fac Dent.* 2016;50(3):8–14.
 53. Ali JA, Vilalta JVD, Melo M, Bagán L, Soldini MC, Nardo CD, et al. What is the frequency of anatomical variations and pathological findings in maxillary sinuses among patients subjected to maxillofacial cone beam computed tomography? A systematic review. *Med Oral Patol Oral Cir Bucal.* 2017;22(4):e400–9.
 54. Schriber M, Arx TV, Sendi P, Jacobs R, Suter VG, Bornstein MM. Evaluating Maxillary Sinus Septa Using Cone Beam Computed Tomography: Is There a Difference in Frequency and Type Between the Dentate and Edentulous Posterior Maxilla? *Int J Oral Maxillofac Implants.* 2017;32(6):1324–32.
 55. Taleghani F, Tehranchi M, Shahab S, Zohri Z. Prevalence, Location, and Size of Maxillary Sinus Septa: Computed Tomography Scan Analysis. *J Contemp Dent Pract.* 2017;18(1):11–5.
 56. Sun W, Xia K, Tang L, Liu C, Zou L, Liu J. Accuracy of panoramic radiography in diagnosing maxillary sinus-root relationship: A systematic review and meta-analysis. *Angle Orthod.* 2018;88(6):819–29.
 57. Hungerbühler A, Rostetter C, Lübbers HT, Rucker M, Stadlinger B. Anatomical characteristics of maxillary sinus septa visualized by cone beam computed tomography. *Int J Oral Maxillofac Surg.* 2019;48(3):382–7.
 58. Constantine S, Clark B, Kiermeier A, Anderson PP. Panoramic radiography is of limited value in the evaluation of maxillary sinus disease. *Oral Surg Oral Med Oral Pathol Oral Radiol.* 2019;127(3):237–46.
 59. Terlemez A, Tassoker M, Kizilcakaya M, Gulec M. Comparison of cone-beam computed tomography and panoramic radiography in the evaluation of maxillary sinus pathology related to maxillary posterior teeth: Do apical lesions increase the risk of maxillary sinus pathology. *Imaging Sci Dent.* 2019;49(2):115–22.
 60. Kirkham-Ali K, Sher LM, Sholapurkar J, A. Comparison of cone-beam computed tomography and panoramic imaging in assessing the relationship between posterior maxillary tooth roots and the maxillary sinus: A systematic review. *J Investig Clin Dent.* 2019;10(3):12402–12402.
 61. Themkumkwun S, Kitisubkanchana J, Waikakul A, Boonsirirseth K. Maxillary molar root protrusion into the maxillary sinus: a comparison of cone beam computed tomography and panoramic findings. *Int J Oral Maxillofac Surg.* 2019;48(12):1570–76.
 62. Lang AC, Schulze RK. Detection accuracy of maxillary sinus floor septa in panoramic radiographs using CBCT as gold standard: a multi-observer receiver operating characteristic (ROC) study. *Clin Oral Investig.* 2019;23(1):99–105.
 63. Al-Zahrani MS, Al-Zahrani AAM, Al-Mutairi AA, Zawawi KD, H K. Prevalence and morphological variations of maxillary sinus septa in different age groups: a CBCT analysis. *Ann Saudi Med.* 2020;40(3):200–206.
 64. Pei J, Liu J, Chen Y, Liu Y, Liao X, Pan J. Relationship between maxillary posterior molar roots and the maxillary sinus floor: Cone-beam computed tomography analysis of a western Chinese population. *J Int Med Res.* 2020;48(6):300060520926896.
 65. Toprak ME, Ataç MS. Maxillary sinus septa and anatomical correlation with the dentition type of sinus region: a cone beam computed tomographic study. *Br J Oral Maxillofac Surg.* 2021;59(4):419–24.
 66. Hameed KS, Elaleem E, Alasmari D, D. Radiographic evaluation of the anatomical relationship of maxillary sinus floor with maxillary posterior teeth apices in the population of Al-Qassim, Saudi Arabia, using cone beam computed tomography. *Saudi Dent J.* 2021;33(7):769–74.
 67. Chaves LLV, Rosado LPL, Piccolo SM, Ferreira LM, Kamburoglu K, Junqueira RB, et al. Evaluation of the Maxillary Sinus of Patients with Maxillary Posterior Implants: A CBCT Cross-Sectional Study. *Diagnosics (Basel).* 2022;12(12):3169.
 68. Yeung AWK, Hung KF, Li DTS, Leung YY. The Use of CBCT in Evaluating the Health and Pathology of the Maxillary Sinus. *Diagnosics.* 2022;12(11):2819.
 69. Eid EA, El-Badawy FM, Hamed WM. Accuracy of intraoral digital radiography in assessing maxillary Sinus-Root relationship compared to CBCT. *Saudi Dent J.* 2022;34(5):397–403.
 70. Talwade P, Deshpande PS, Pene S, Kumar S, Kudagi V, Limaye M. Incidental Paranasal Sinus Findings on Computed Tomography Images of Pediatric Patients: A Cross-sectional Prevalence Study. *Int J Clin Pediatr Dent.* 2023;16(2):292–4.
 71. Kim JH, Min EJ, Ko Y, Kim DH, Park JB. Change in Maxillary Sinus Mucosal Thickness in Patients with Preoperative Maxillary Sinus Mucosal Thickening as Assessed by Otolaryngologists: A Retrospective Study. *Medicina (Kaunas).* 2023;59(10):1750.
 72. Fischborn AR, Andreis JD, Wambier LM, Pedroso CM, Claudino M, Franco GCN. Performance of panoramic radiography compared with computed tomography in the evaluation of pathological changes in the maxillary sinuses: a systematic review and meta-analysis. *Dentomaxillofac Radiol.* 2023;52(5):20230067.
 73. Altayar BA, Al-Tayar B, Lin W, Al-Wesabi SN, Al-Shujaa EA, Sakran K, et al. Cone-beam computed tomographic analysis of maxillary sinus septa among Yemeni population: a cross-sectional study. *BMC Oral Health.* 2023;23(1):466.
 74. Alassaf MS, Alolayan A, Almuzaini E, Masoudi AA, Alturki K, Alsaedi AK, et al. Prevalence and Characteristics of the Maxillary Sinus Septa in a Saudi Arabian Sub-population: A Retrospective Cone Beam Computed Tomography (CBCT)-Based Study. *Cureus.* 2023;15(10):e47605.
 75. Pommer B, Ulm C, Lorenzoni M, Palmer R, Watzek G, Zechner W. Prevalence, location and morphology of maxillary sinus septa: systematic review and meta-analysis. *J Clin Periodontol.* 2012;39(8):769–73.
 76. Li J, Zhou ZX, Yuan ZY, Yuan H, Sun C, Chen N. An anatomical study of maxillary sinus septum of Han population in Jiangsu region using cone-beam CT. *Shanghai Kou Qiang Yi Xue.* 2013;22(1):52–7.

Author biography

Shweta Singh, Senior Lecturer

Priyanka Khanna, Post Graduate Student

Priya Singh, Associate Professor

Deepak Umopathy, Professor and Head

Cite this article: Khanna P, Singh P, Umopathy D, Singh S. Evaluation of maxillary sinus in health and disease through CBCT imaging: A literature review. *Int J Oral Health Dent* 2024;10(3):153-165.